CASE REPORT

Open Access



Efficacy of sorafenib in BRAF-mutated nonsmall-cell lung cancer (NSCLC) and no response in synchronous BRAF wild typehepatocellular carcinoma: a case report

Andrea Casadei Gardini^{1*}, Elisa Chiadini², Luca Faloppi³, Giorgia Marisi², Angelo Delmonte¹, Mario Scartozzi⁴, Cristian Loretelli³, Alessandro Lucchesi¹, Devil Oboldi⁵, Alessandra Dubini⁶, Giovanni Luca Frassineti¹ and Paola Ulivi²

Abstract

Background: Sorafenib is a multi-targeted kinase inhibitor with a demonstrated activity in renal cell carcinoma (RCC) and hepatocellular carcinoma (HCC), and it is currently used for the treatment of these pathologies. Ongoing clinical trials are studying its activity in other malignancies, such as non-small-cell lung cancer (NSCLC). However, no biological marker is known to define either the sensitivity or resistance to the drug.

Case presentation: Here we report a case of a patient with two synchronous tumors, HCC and NSCLC, with metastases in the contralateral lung and bone. The patient was treated with gemcitabine as first line, with a resulting progressive disease after two months, and then with sorafenib at standard dosage in the second line setting. After 6 months of treatment CT scan showed a partial response in the primary lesion of the lung, complete response of the metastasis in the contralateral lung, and stability of HCC. The patient had progression in the lung, liver and bone after 13 months of therapy. A molecular characterization of NSCLC and HCC lesions was performed, revealing a *BRAF* exon 11 mutation (G469V) only in NSCLC. We hypothesize that the response observed in NSCLC lesions could be due to the presence of *BRAF* mutation, and that this alteration could be responsible in determining sorafenib sensitivity.

Conclusions: Results observed in this case encourage further research on the activity of sorafenib in both HCC and NSCLC, based on the presence of *BRAF* mutation. This could lead to a selection of HCC patients to be treated with this drug, and could help identify a novel treatment strategy for *BRAF*-mutated NSCLC patients.

Keywords: Case report, BRAF, HCC, NSCLC, Sorafenib

Background

Sorafenib is a multi-targeted kinase inhibitor with proven activity in renal cell carcinoma (RCC) and hepatocellular carcinoma (HCC) [1, 2]. It was originally discovered as an inhibitor of Raf-1 kinase, but was found to have an expanded target profile with potent activity against other kinases including BRAF, vascular endothelial growth factor receptor (VEGFR)-1, VEGFR-2, VEGFR-3, platelet derived growth factor (PDGFR)- β , KIT, Flt-3, and RET. It has a broad-spectrum efficacy in human tumor xenograft models including NSCLC [3, 4].

* Correspondence: andrea.casadei@irst.emr.it

¹Department of Medical Oncology, Istituto Scientifico Romagnolo per lo Studio e Cura dei Tumori (IRST) IRCCS, 47014 Meldola, Italy Full list of author information is available at the end of the article NSCLC seemed an ideal disease in which to further investigate sorafenib based on the frequency of *RAS* mutations, particularly in adenocarcinomas [5–7]. Several clinical trials have evaluated sorafenib in the treatment of advanced NSCLC alone or in combination with chemotherapy or targeted agents, without reaching consistent results on efficacy [8–11]. Markers of sorafenib efficacy or resistance have yet to be identified [12–15].

Case presentation

We present a case of a 74-year-old man smoker patient with NSCLC with bone metastases (T2NXM1) and HCC (BCLC stage C). The patient had a related liver cirrhosis metabolic syndrome, good liver function (Child Pugh A5),



© 2016 The Author(s). **Open Access** This article is distributed under the terms of the Creative Commons Attribution 4.0 International License (http://creativecommons.org/licenses/by/4.0/), which permits unrestricted use, distribution, and reproduction in any medium, provided you give appropriate credit to the original author(s) and the source, provide a link to the Creative Commons license, and indicate if changes were made. The Creative Commons Public Domain Dedication waiver (http://creativecommons.org/publicdomain/zero/1.0/) applies to the data made available in this article, unless otherwise stated.

and reported a diabetes mellitus type II in his past medical history. In July 2014 for chest and abdominal pain he performed a CT scan with evidence of lung and liver lesions, and bone metastasis. Lung biopsy performed on primary lung lesion showed pulmonary adenocarcinoma (TTF1 positive and p40 negative) (Fig. 1a-b) and liver biopsy showed HCC (grade 2 Edmondson) (Fig. 1c-d). As the patient was not in good clinical conditions due to grade 2 asthenia, we decided to start with gemcitabine in monochemotherapy in August 2014. After 2 months of chemotherapy a further CT scan showed a disease progression in both the lung and the liver. We decided to initiate treatment with sorafenib with standard schedule (400 mg bid continuously).

CT scan before therapy showed that the primary liver lesion measured 97 mm \times 98.3 mm (Fig. 2a). The primary lung lesion measured 40.9 mm \times 29.3 mm (Fig. 2d) and the metastasis in the contralateral lung measured 27 mm \times 25 mm (Fig. 2d). After 20 days we decided to reduce the dose of sorafenib to 400 mg per day for adverse events (hypertension grade 2 and mucositis grade 3). This dose was maintained until progression, without adverse events. CT scan after 2 months showed partial response in both lung lesions and stable disease in the liver and bone lesions. CT scan after 6 months of therapy showed partial response of the primary lung lesion and complete response of the lung metastasis (Fig. 2e). HCC was stable (Fig. 2b). After 13 months of therapy CT scan showed a disease progression in both the lung and the liver (Fig. 2c-f). Due to poor performance status of the patient we decided to treat patient with only best supportive care.

The pulmonary lesion underwent routine diagnostic molecular characterization for *EGFR*, *KRAS*, NRAS, *PIK3CA*, *BRAF*, *ERBB2*, *ALK*, *DDR2*, *MAP2K1*, *RET* mutations using Myriapod Lung Status (MassARRAY Sequenom). Results revealed an exon 11 point mutation on *BRAF* gene (G469V).

The same analysis was performed on the liver lesion, with no mutations in the different genes. Genomic DNA extraction from both lesions was performed starting from tumor sections composed of about 70 % of tumor cells.

Taking into consideration our previous results obtained in HCC patients, in which we have demonstrated that specific polymorphisms of *eNOS*, *VEGFA*, *VEGFC* and *HIF-1alpha* seem to correlate with response to sorafenib [16–18], we performed the analysis of such polymorphisms on our patient. Results showed an homozygous status for *eNOS* VNTR (4bb) and *HIF-1alpha* rs12434438 GG. Both of these polymorphisms were associated with a worse prognosis in our previous studies [16–18].

The molecular determinations performed on the liver lesion (not part of routine molecular diagnostics) and the polymorphism analyses, both part of an ongoing research protocol on liver cancer approved by our Local Ethics Committee, were carried out after obtaining written consent from the patient.

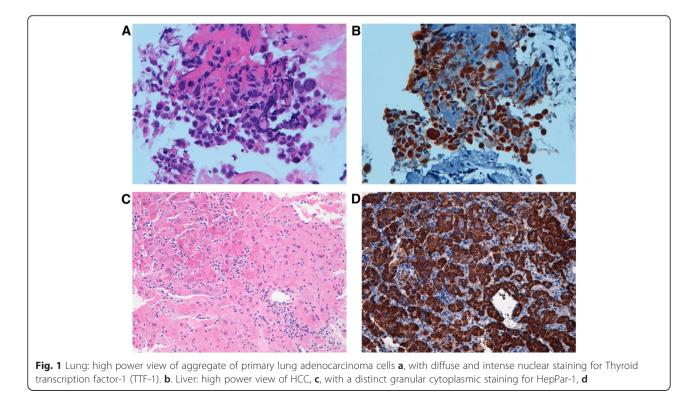

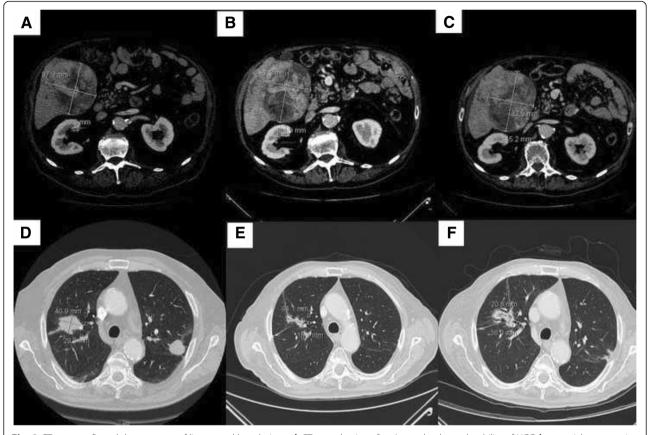

Fig. 2 CT scan confirmed the presence of liver, **a** and lung lesions, **d**. CT re-evaluation after 6 months showed stability of HCC, **b**, a partial response in the right lobe of the lung and a complete response in the left lobe of the lung, **e**. Disease progression in the lung and liver, **c-f**

Conclusions

In this case report we showed that BRAF-mutated tumors could be responsive to sorafenib. Results of recent studies have shown an activity of anti-BRAF agents, such as vemurafenib and dabrafenib, in BRAF V600E-mutated NSCLC patients [19, 20]. In a retrospective study performed on BRAF mutated NSCLC patients receiving anti-BRAF treatment outside clinical studies, one patient was treated with sorafenib showing a partial response [21]. Very few data are present in the literature on the role of BRAF non-V600E mutations in determining the type of response to anti-BRAF agents in NSCLC. A case report of a patient with BRAF G469L demonstrated absence of response to vemurafenib [22]. Conversely, another case report of a patient with lung adenocarcinoma harboring BRAF G469R mutation, showed a strong and rapid response to sorafenib [5] for up to 6 months. Moreover, a recent case report demonstrated a strong and durable response to sorafenib in a patient with lung adenocarcinoma carrying an ARAF (p. S214C) mutation [23], suggesting the potential of this drug in treating patients with alterations in this pathway. No clinical studies have evaluated the role of sorafenib in BRAF mutated NSCLC patients, and clinical trials on sorafenib in unselected patients with advanced NSCLC have demonstrated modest activity, with no survival advantage [7, 10]. A phase II study evaluated the activity of sorafenib in an unselected NSCLC case series. In this study, performed on 34 patients, 2 partial responses and 20 stable diseases were observed, without correlation with neither *KRAS* nor *EGFR* statuses. However, *BRAF* status was not determined [24].

We report a case showing efficacy of sorafenib in one NSCLC patient carrying an exon 11 G469V BRAF mutation. The patient, treated with sorafenib for synchronous HCC, showed a good response in lung lesions, carrying the BRAF mutation, whereas no response was observed in the hepatic lesion, which was *BRAF* wt. Conflicting results are found in the literature on the frequency of BRAF mutation in HCC, as about 20 % of HCC mutated in one Italian study [25], whereas no or a very low mutation rate was observed in other studies [26, 27]. However, no results are reported on the correlation between BRAF mutation and sorafenib response in this pathology. Results of this case report seem to suggest that sorafenib activity could be more evident in lesions carrying a BRAF mutation (lung lesions in this case), with respect to the BRAF wt lesion (hepatic lesion). Although no correlation

has been observed between sorafenib and *KRAS* mutation, the association with *BRAF* mutation remains to be established. As biochemical assays, performed to demonstrate the activity of the drug on the different components of RAF/MEK/ERK pathway, showed that the higher activity of sorafenib is evident against CRAF and BRAF (both wt and mutant) proteins [28], we hypothesized that sorafenib could be effective in *BRAF* mutated cells, where the RAF pathway is constitutively activated.

With regard to polymorphisms analyses, the results indicated a patient genotype correlated to a worse prognosis, as we previously found [16-18], in accordance with the absence of response observed in this patient's HCC lesion.

In conclusion, our results suggest that sorafenib could be effective in *BRAF*-mutated tumors. Considering that sorafenib is able to induce clinical response in about 30 % of HCC patients, it could be worth verifying the real frequency of *BRAF* mutations in this type of cancer, and whether a higher frequency of mutation is related to sorafenib response. In addition, clinical trials that evaluate the efficacy of sorafenib in NSCLC patients carrying *BRAF* mutations would be highly beneficial.

Abbreviations

HCC, hepatocellular carcinoma; NSCLC, non-small cell lung cancer; RCC, renal cell carcinoma

Acknowledgements

The authors would like to thank Veronica Zanoni for editing the manuscript.

Funding

No funding was received.

Availability of data and materials

The raw data relating to all the molecular analyses carried out are archived and freely available to any scientist wishing to use them for non-commercial purposes, without breaching participant confidentiality.

Authors' contributions

ACG and AD treated and observed the patient, performed the literature research and drafted the manuscript. DO performed the CT scans. PU, EC, GM and CL performed the molecular analyses. EC, LC, GM, AD, MS, CL, AL and GLF revised the manuscript. PU performed the literature research and drafted the manuscript. All authors read and approved the final manuscript.

Competing interests

The authors declare that they have no competing interests.

Consent to publish

Written informed consent for publication of clinical data and images was obtained from the patient's family. A copy of the consent form is available for review by the Editor of this journal.

Ethics approval and consent to participate

The molecular characterization not part of routine molecular diagnostic procedures were performed after written consent relative to an ongoing research protocol on liver cancer approved by our Local Ethics Committee.

Author details

¹Department of Medical Oncology, Istituto Scientifico Romagnolo per lo Studio e Cura dei Tumori (IRST) IRCCS, 47014 Meldola, Italy. ²Biosciences Laboratory, Istituto Scientifico Romagnolo per lo Studio e Cura dei Tumori (IRST) IRCCS, Meldola, Italy. ³Department of Medical Oncology, AO Ospedali Riuniti, Università Politecnica delle Marche, Ancona, Italy. ⁴Department of Medical Oncology, University of Cagliari, Cagliari, Italy. ⁵Radiology Unit, Istituto Scientifico Romagnolo per lo Studio e Cura dei Tumori (IRST) IRCCS, Meldola, Italy. ⁶Pathology Unit, Morgagni-Pierantoni Hospital, Forlì, Italy.

Received: 25 April 2016 Accepted: 16 June 2016 Published online: 07 July 2016

References

- Llovet JM, Ricci S, Mazzaferro V, Hilgard P, Gane E, Blanc JF, De Oliveira AC, Santoro A, Raoul JL, Forner A, Schwartz M, Porta C, Zeuzem S, Bolondi L, Greten TF, Galle PR, Seitz JF, Borbath I, Haussinger D, Giannaris T, Shan M, Moscovici M, Voliotis D, Bruix J, SHARP Investigators Study Group. Sorafenib in advanced hepatocellular carcinoma. N Engl J Med. 2008;359(4):378–90.
- Escudier B, Eisen T, Stadler WM, Szczylik C, Oudard S, Siebels M, Negrier S, Chevreau C, Solska E, Desai AA, Rolland F, Demkow T, Hutson TE, Gore M, Freeman S, Schwartz B, Shan M, Simantov R, Bukowski RM, TARGET Study Group. Sorafenib in advanced clear-cell renal-cell carcinoma. N Engl J Med. 2007;356(2):125–34.
- Lyons JF, Wilhelm S, Hibner B, Bollag G. Discovery of a novel Raf kinase inhibitor. Endocr Relat Cancer. 2001;8(3):219–25.
- Clark JW, Eder JP, Ryan D, Lathia C, Lenz HJ. Safety and pharmacokinetics of the dual action Raf kinase and vascular endothelial growth factor receptor inhibitor, BAY 43–9006, in patients with advanced, refractory solid tumors. Clin Cancer Res. 2005;11(15):5472–80.
- Sereno M, Moreno V, Moreno Rubio J, Gomez-Raposo C, Garcia Sanchez S, Hernandez Jusdado R, Falagan S, Zambrana Tebar F, Casado Saenz E. A significant response to sorafenib in a woman with advanced lung adenocarcinoma and a BRAF non-V600 mutation. Anticancer Drugs. 2015; 26(9):1004–7.
- Goldman JM, Gray JE. BRAF V600E mutations: a series of case reports in patients with non-small cell lung cancer. Cancer Genet. 2015;208(6):351–4.
- Wakelee HA, Lee JW, Hanna NH, Traynor AM, Carbone DP, Schiller JH. A double-blind randomized discontinuation phase-II study of sorafenib (BAY 43–9006) in previously treated non-small-cell lung cancer patients: eastern cooperative oncology group study E2501. J Thorac Oncol. 2012;7(10):1574–82.
- Zhou Q, Zhou CC, Chen GY, Cheng Y, Huang C, Zhang L, Xu CR, Li AW, Yan HH, Su J, Zhang XC, Yang JJ, Wu YL. A multicenter phase II study of sorafenib monotherapy in clinically selected patients with advanced lung adenocarcinoma after failure of EGFR-TKI therapy (Chinese Thoracic Oncology Group, CTONG 0805). Lung Cancer. 2014;83(3):369–73.
- Sharma N, Pennell N, Nickolich M, Halmos B, Ma P, Mekhail T, Fu P, Dowlati A. Phase II trial of sorafenib in conjunction with chemotherapy and as maintenance therapy in extensive-stage small cell lung cancer. Invest New Drugs. 2014;32(2):362–8.
- Dingemans AM, Mellema WW, Groen HJ, Van Wijk A, Burgers SA, Kunst PW, Thunnissen E, Heideman DA, Smit EF. A phase II study of sorafenib in patients with platinum-pretreated, advanced (Stage IIIb or IV) non-small cell lung cancer with a KRAS mutation. Clin Cancer Res. 2013;19(3):743–51.
- Paz-Ares LG, Biesma B, Heigener D, Von Pawel J, Eisen T, Bennouna J, Zhang L, Liao M, Sun Y, Gans S, Syrigos K, Le Marie E, Gottfried M, Vansteenkiste J, Alberola V, Strauss UP, Montegriffo E, Ong TJ, Santoro A, NSCLC [non-smallcell lung cancer] Research Experience Utilizing Sorafenib (NExUS) Investigators Study Group. Phase III, randomized, double-blind, placebocontrolled trial of gemcitabine/cisplatin alone or with sorafenib for the firstline treatment of advanced, nonsquamous non-small-cell lung cancer. J Clin Oncol. 2012;30(25):3084–92.
- Shao YY, Hsu CH, Cheng AL. Predictive biomarkers of antiangiogenic therapy for advanced hepatocellular carcinoma: where are we? Liver Cancer. 2013;2(2):93–107.
- Llovet JM, Pena CE, Lathia CD, Shan M, Meinhardt G, Bruix J, SHARP Investigators Study Group. Plasma biomarkers as predictors of outcome in patients with advanced hepatocellular carcinoma. Clin Cancer Res. 2012; 18(8):2290–300.
- Casadei Gardini A, Marisi G, Scarpi E, Scartozzi M, Faloppi L, Silvestris N, Masi G, Vivaldi C, Brunetti O, Tamberi S, Foschi FG, Tamburini E, Tenti E, Ricca Rosellini S, Ulivi P, Cascinu S, Nanni O, Frassineti GL. Effects of metformin on clinical outcome in diabetic patients with advanced HCC receiving sorafenib. Expert Opin Pharmacother. 2015;16(18):2719–25.

- 15. Casadei Gardini A, Scarpi E, Marisi G, Foschi FG, Donati G, Giampalma E, et al. Early onset of hypertension and serum electrolyte changes as potential predictive factors of activity in advanced HCC patients treated with sorafenib: results from a retrospective analysis of the HCC-AVR group. Oncotarget. 2016.
- Casadei-Gardini A, Marisi G, Faloppi L, Scarpi E, Foschi F, lavarone M, et al. eNOS polymorphisms and clinical outcome in advanced HCC patients receiving sorafenib: final results of the ePHAS study. Oncotarget. 2016;4.
- Scartozzi M, Faloppi L, Svegliati Baroni G, Loretelli C, Piscaglia F, Iavarone M, Toniutto P, Fava G, De Minicis S, Mandolesi A, Bianconi M, Giampieri R, Granito A, Facchetti F, Bitetto D, Marinelli S, Venerandi L, Vavassori S, Gemini S, D'Errico A, Colombo M, Bolondi L, Bearzi I, Benedetti A, Cascinu S. VEGF and VEGFR genotyping in the prediction of clinical outcome for HCC patients receiving sorafenib: the ALICE-1 study. Int J Cancer. 2014;135(5): 1247–56.
- Faloppi L, Casadei Gardini A, Masi G, Silvestris N, Loretelli C, Ulivi P, et al. Angiogenesis polymorphisms profile in the prediction of clinical outcome of advanced HCC patients receiving sorafenib: Combined analysis of VEGF and HIF-1α—Final results of the ALICE-2 study. J Clin Oncol. 2016;34.
- Planchard D, Kim T, Mazières J, Quoix E, Riely G, Barlesi F, Souquet P, Smit E, Groen H, Kelly R, Cho B, Socinski M, Tucker C, Ma B, Mookerjee B, Curtis C, Johnson B. Dabrafenib in patients with BRAF V600E-mutant advanced nonsmall cell lung cancer (NSCLC): A multicenter, open-label, phase II trial (BRF113928). Ann Oncol. 2014;25:5.
- Hyman D, Blay J, Chau I, Raje N, Elez Fernandez M, Wolf J, et al. VE-BASKET, a first-in-kind, phase II, histology-independent "basket" study of vemurafenib (VEM) in nonmelanoma solid tumors harboring BRAF V600 mutations (V600m). J Clin Oncol. 2014;32.
- Gautschi O, Milia J, Cabarrou B, Bluthgen MV, Besse B, Smit EF, Wolf J, Peters S, Fruh M, Koeberle D, Oulkhouir Y, Schuler M, Curioni-Fontecedro A, Huret B, Kerjouan M, Michels S, Pall G, Rothschild S, Schmid-Bindert G, Scheffler M, Veillon R, Wannesson L, Diebold J, Zalcman G, Filleron T, Mazieres J. Targeted Therapy for Patients with BRAF-Mutant Lung Cancer: Results from the European EURAF Cohort. J Thorac Oncol. 2015;10(10):1451–7.
- Gautschi O, Peters S, Zoete V, Aebersold-Keller F, Strobel K, Schwizer B, Hirschmann A, Michielin O, Diebold J. Lung adenocarcinoma with BRAF G469L mutation refractory to vemurafenib. Lung Cancer. 2013;82(2):365–7.
- Imielinski M, Greulich H, Kaplan B, Araujo L, Amann J, Horn L, Schiller J, Villalona-Calero MA, Meyerson M, Carbone DP. Oncogenic and sorafenibsensitive ARAF mutations in lung adenocarcinoma. J Clin Invest. 2014;124(4): 1582–6.
- Kelly RJ, Rajan A, Force J, Lopez-Chavez A, Keen C, Cao L, Yu Y, Choyke P, Turkbey B, Raffeld M, Xi L, Steinberg SM, Wright JJ, Kummar S, Gutierrez M, Giaccone G. Evaluation of KRAS mutations, angiogenic biomarkers, and DCE-MRI in patients with advanced non-small-cell lung cancer receiving sorafenib. Clin Cancer Res. 2011;17(5):1190–9.
- Colombino M, Sperlongano P, Izzo F, Tatangelo F, Botti G, Lombardi A, Accardo M, Tarantino L, Sordelli I, Agresti M, Abbruzzese A, Caraglia M, Palmieri G. BRAF and PIK3CA genes are somatically mutated in hepatocellular carcinoma among patients from South Italy. Cell Death Dis. 2012;3, e259.
- Hou W, Liu J, Chen P, Wang H, Ye BC, Qiang F. Mutation analysis of key genes in RAS/RAF and PI3K/PTEN pathways in Chinese patients with hepatocellular carcinoma. Oncol Lett. 2014;8(3):1249–54.
- 27. Tannapfel A, Sommerer F, Benicke M, Katalinic A, Uhlmann D, Witzigmann H, Hauss J, Wittekind C. Mutations of the BRAF gene in cholangiocarcinoma but not in hepatocellular carcinoma. Gut. 2003;52(5):706–12.
- 28. Wilhelm SM, Carter C, Tang L, Wilkie D, McNabola A, Rong H, Chen C, Zhang X, Vincent P, McHugh M, Cao Y, Shujath J, Gawlak S, Eveleigh D, Rowley B, Liu L, Adnane L, Lynch M, Auclair D, Taylor I, Gedrich R, Voznesensky A, Riedl B, Post LE, Bollag G, Trail PA. BAY 43–9006 exhibits broad spectrum oral antitumor activity and targets the RAF/MEK/ERK pathway and receptor tyrosine kinases involved in tumor progression and angiogenesis. Cancer Res. 2004;64(19):7099–109.

Submit your next manuscript to BioMed Central and we will help you at every step:

- We accept pre-submission inquiries
- Our selector tool helps you to find the most relevant journal
- We provide round the clock customer support
- Convenient online submission
- Thorough peer review
- Inclusion in PubMed and all major indexing services
- Maximum visibility for your research

Submit your manuscript at www.biomedcentral.com/submit

