CASE REPORT

Open Access



Arthropathy-related pain in a patient with congenital impairment of pain sensation due to hereditary sensory and autonomic neuropathy type II with a rare mutation in the *WNK1/HSN2* gene: a case report

Keiko Yamada^{1,2}, Junhui Yuan³, Tomoo Mano⁴, Hiroshi Takashima³ and Masahiko Shibata^{1,5*}

Abstract

Background: Hereditary sensory and autonomic neuropathy (HSAN) type II with *WNK1/HSN2* gene mutation is a rare disease characterized by early-onset demyelination sensory loss and skin ulceration. To the best of our knowledge, no cases of an autonomic disorder have been reported clearly in a patient with *WNK/HSN2* gene mutation and only one case of a Japanese patient with the *WNK/HSN2* gene mutation of HSAN type II was previously reported.

Case presentation: Here we describe a 54-year-old woman who had an early childhood onset of insensitivity to pain; superficial, vibration, and proprioception sensation disturbances; and several symptoms of autonomic failure (e.g., orthostatic hypotension, fluctuation in body temperature, and lack of urge to defecate). Genetic analyses revealed compound homozygous mutations in the *WNK1/HSN2* gene (c.3237_3238insT; p.Asp1080fsX1). The patient demonstrated sensory loss in the "stocking and glove distribution" but could perceive visceral pain, such as menstrual or gastroenteritis pain. She experienced frequent fainting episodes. She had undergone exenteration of the left metatarsal because of metatarsal osteomyelitis at 18 years. Sural nerve biopsy revealed a severe loss of myelinated and unmyelinated nerves. She complained of severe pain in multiple joints, even on having pain impairment. Although non-steroidal anti-inflammatory drugs are generally more effective than acetaminophen for arthritis, in our case, they were ineffective and acetaminophen (2400 mg/day) adequately controlled her pain and improved quality of life. Over 3 months, the numerical rating scale, pain interference scale of the Brief Pain Inventory, and the Pain Catastrophizing Scale decreased from 6/10 to 3/10, from 52/70 to 20/70, and from 22/52 to 3/52 points, respectively.

Conclusions: This is the second reported case of a Japanese patient with *WNK/HSN2* gene mutation of HSAN type II and the first reported case of an autonomic disorder in a patient with the *WNK/HSN2* gene mutation. Acetaminophen adequately controlled arthropathy related pain in a patient with congenital impairment of pain sensation.

Keywords: Hereditary sensory and autonomic neuropathies, Arthropathy, Demyelinating diseases, Acetaminophen, Case report

⁵Department of Pain Medicine, Osaka University Graduate School of Medicine, 2-2 Yamadaoka, Suita-shi, Osaka 565-0871, Japan

Full list of author information is available at the end of the article



© 2016 The Author(s). **Open Access** This article is distributed under the terms of the Creative Commons Attribution 4.0 International License (http://creativecommons.org/licenses/by/4.0/), which permits unrestricted use, distribution, and reproduction in any medium, provided you give appropriate credit to the original author(s) and the source, provide a link to the Creative Commons license, and indicate if changes were made. The Creative Commons Public Domain Dedication waiver (http://creativecommons.org/publicdomain/zero/1.0/) applies to the data made available in this article, unless otherwise stated.

^{*} Correspondence: mshibata@pain.med.osaka-u.ac.jp

¹Center for Pain Management, Osaka University Hospital, 2-15 Yamadaoka, Suita-shi, Osaka 565-0871, Japan

Background

Hereditary sensory and autonomic neuropathies (HSANs) are clinical and genetic disorders of the peripheral nerve [1]. HSANs are linked to 12 genes and have been classified into types I-V on the basis of age at onset, mode of inheritance, and predominant clinical symptoms [1]. Patients with HSAN type II present with loss of pain, temperature, and touch and mutations in the hands and feet [1]. Autonomic disorder is not a dominant feature of HSAN type II, although this disease is called "hereditary sensory and autonomic neuropathy" [1]. HSAN type II, with mutation in the nervous system-specific HSN2 exon of the withno-lysine(K)-1 (WNK1) gene (HSN2/WNK1), is a very rare autosomal recessive disease. A few cases of WNK1/HSN2 have been reported among the following ethnic groups: French-Canadian families (c.594delA, c.918_919insA, c.943c > T) [2, 3], a Lebanese family (c.947delC) [4], and two British families (c.60_61delTG + c.1168_1171delA-CAG and c.1168_1171delACAG + c.1168_1171delACAG) [5] and in Austrian (c.550C > T) [6], Italian (c.255delC), c.1089_1090insT) [6], Belgian (c.1064_1065delTC) [6], Polish (c.539_540delAG, c.2897_2898delAG) [7], Korean (c.1134_1135insT, c.217C > T) [8], and Japanese (c.1134_1135insT) [9] ethnicities. With the exception of dry hands in a Korean case, autonomic complications have not been reported in patients with HSAN type II with HSN/WNK1 mutation [8].

Charcot arthropathy includes deforming and destructive process in joints and is one of the complications of neurosensory disorders [10]. The lack of protective sensation in patients with sensory neuropathies could cause delayed identification of bone injuries by overload [10]. Because of the lack of sensation experienced by patients with Charcot arthropathy, they are not expected to experience much pain despite severe deformation. However, a previous study reported that among 55 patients with Charcot arthropathy, more than 75 % complained of pain in the foot at the final stage of deformation, although all patients had clinical loss of sensation [11]. The reasons for this remain unclear.

Case presentation

A 54-year-old woman presented with loss of touch, temperature, position, and vibration sense and taste disorder, and she was insensitive to pain at the body surface since infancy. She also suffered from an autonomic disorder, with symptoms, such as orthostatic hypotension, fluctuation in body temperature, and lack of urge to defecate.

She had normal mental growth and development, although she did not walk until 18 months of age. Her family history was unremarkable; she had a healthy younger sister and her parents were not related (Fig. 1). She had repeated injuries during childhood because of insensitivity to pain, and she was diagnosed with Freiberg disease at 6 years. She experienced frequent fainting episodes and was diagnosed with an autonomic nervous system imbalance at 21 years. Even in cold temperatures, she perspired on her back and reported not needing a snowsuit. She did not have high blood pressure.

After repeated jumping from a squatting position in gym class at 14 years, the sole of her left foot developed severe blisters, and the wounds transitioned into metatarsal osteomyelitis after a few weeks. As a result of the refractory osteomyelitis, a left metatarsal was replaced by an autogenous bone graft when she was 18 years. It took approximately 10 years to recover fully from the wounds.

She had migraine since childhood until she was 20 years and took a painkiller (an antipyrine medication) daily during that time. Although she could feel a tooth-ache/headache, she lacked sensation on the surface of her face, except around the jaw. She showed a "stocking and glove distribution", and the detection range of sensation varied along a gradient from the periphery to center. She could perceive visceral pain, such as menstrual or gastroenteritis pain, which she controlled with an antipyrine medication. Since 42 years of age, she started using a cane for walking outside.

Although she had known that she was different from others concerning pain perception since childhood, she and her parents had never consulted a doctor regarding the impaired pain sensation until 48 years of age.

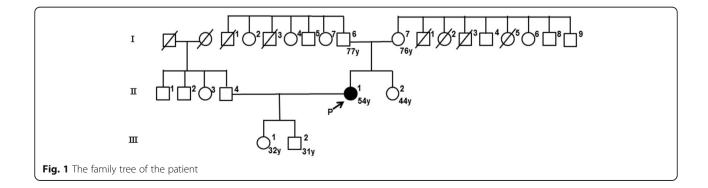

At 48 years of age, the patient developed sudden severe pain and swelling in her right joint, and her previous physician diagnosed Charcot arthropathy (X-ray photograms are shown in Fig. 2). At 50 years of age, she was confined to a wheelchair to avoid putting weight on her joints. The pain gradually affected multiple joints over subsequent years. Non-steroidal anti-inflammatory drugs (NSAIDs) improved her joint pain to a limited degree. At 54 years of age, her joint pain became intolerable. NSAIDs were not effective enough for her to resume activities of daily living. Mexiletine hydrochloride treatment was not effective. She experienced side effects of pregabalin and duloxetine. Subsequently, her physician referred her to our multidisciplinary center for pain management. She was diagnosed with HSAN type II using molecular genetic analysis and was prescribed acetaminophen (2400 mg/day), which controlled her pain very well and improved her quality of life.

During our follow-up, she reported: "one day severe 'electric-shock-like or piercing pain' occurred, and which made me suffer few times per hour and keeping for months after this episode, and which was naturally decreased."

Pain-related assessment

Brief Pain Inventory (BPI), including numerical rating scale (NRS) [12, 13], was used to assess pain intensity and interference. Pain-related psychosocial factors were quantitated using the Hospital Anxiety and Depression scale (HADS) [14] and Pain Catastrophizing Scale (PCS) [15]. NRS and pain interference scale of BPI decreased from 6/10 to 3/10 and from 52/70 to 20/70 points, respectively, over 3 months. PCS scores also decreased from 22/52 to 3/52 points. At baseline, HADS indicated normal mental state; both the anxiety and depressive scales of HADS were relatively low (both 5/21 points) despite severe pain. After 3 months, the anxiety and depressive scales of HADS decreased from 5/21 to 3/21 points and from 5/21 to 4/21 points, respectively.

Neurological examination

A neurological examination revealed normal mental status, speech, and comprehension and intact cranial

nerve-innervated muscles. Manual muscle testing revealed moderate weakness in the distal parts of the extremities and mild weakness in the proximal parts. Grip strength was significantly reduced (right, 4.0 kg; left, 6.0 kg). Deep tendon reflexes were absent. Plantar responses were flexor on both sides. The sensory examination revealed that the tactile and pinprick sensations were moderately decreased in the face and trunk and severely diminished in the upper and lower distal extremities. Sensations were diminished in a stocking and glove pattern. The vibration sense was reduced till the knees and absent in the ankles. The joint position sense was absent at the hallux. There was no apparent laterality of the sensory disturbance. Pseudoathetosis was observed in the upper limbs, and Romberg's test was not positive in the seated position. With the exception of abnormal sweating, thermoregulatory failure, and lack of urge to defecate, there were no signs of autonomic dysfunction, such as pupillary responses, dry eyes, or dry mouth. Her blood pressure was 138/85 bpm in the supine position and 126/72 bpm while standing. The head-up tilt test did not reveal any orthostatic intolerance. On electrocardiogram, the coefficient of variation of the R-R intervals (CVR-R) measured at rest was normal. The early and delayed heart-to-mediastinum (H/M) ratio was not decreased on 123I-MIBG myocardial scintigraphy (early: 3.14, delay: 2.97).

Nerve conduction and electromyographic evaluation

The nerve conduction study revealed normal compound muscle action potentials (CMAPs) values, except for a slightly reduced motor nerve conduction velocity of 50.0 m/s, 41.0 m/s, and 39.0 m/s in the median, peroneal, and tibial nerves, respectively. The velocity was in the normal range in the ulnar nerve (>50.5 m/s) and in the tibial and peroneal nerves (>48.0 m/s). The sensory nerve action potentials of the median, ulnar, and sural nerves were not evoked. The electromyography revealed a reduction in recruitment in the distal muscles of the upper and lower limbs. The patient was diagnosed with pure sensory neuropathy.

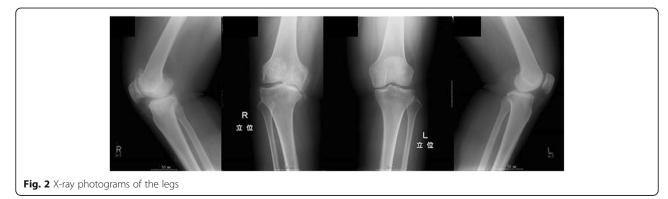

Pathologic examination

Sural nerve biopsy revealed a severe loss of myelinated and unmyelinated nerve which were observed by light microscopy of the epon section with toluidine blue staining (Fig. 3a, b) and electron microscopy (Fig. 4a, b). Collagen pockets, which were indicative of unmyelinated nerve loss, were observed by electron microscopy (indicated by the arrows in Fig. 4c). Myelinated nerve tissue was completely lost. The density of unmyelinated nerve tissue (7620 per mm²), calculated by electron microscopy, was significantly decreased. Skin biopsy was not performed.

Molecular genetic analysis

Mutation screening was conducted as previously described [16]. Target sequencing with 16 HSAN diseaserelated genes were conducted using Illumina MiSeq (Illumina Inc., San Diego, CA, USA). The *WNK1* mutation observed in this patient was validated by Sanger sequencing. A homozygous frame shift mutation was identified in the *WNK1/HSN2* gene c.3237_3238insT (p.Asp1080fsX1; ENST00000537687), which was previously reported as c.1134_1135insT (p.Asp379fsX1; ENST00000574564) [8, 9]. This mutation is absent in 1000

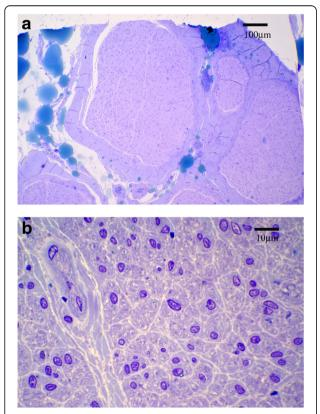

Fig. 3 Sural nerve biopsy viewed under light microscopy of the epon section with toluidine blue staining. Light microscopy findings(a) Low-power image, b High-power image

Genomes, ExAC, or HGVD, which comprises exome sequencing of 1208 Japanese individuals (http://www.genome.med.kyoto-u.ac.jp/SnpDB/).

Conclusion

We would like to highlight three important points from this case. First, this is the second case of *WNK/HSN2* gene mutation of HSAN type II reported in a Japanese patient. Second, this is the first reported case of an autonomic disorder in a patient with the *WNK/HSN2* gene mutation. Third, the patient's arthropathy-related pain, despite congenital impairment of pain sensation, was a noteworthy symptom.

The current patient is the second reported case of a patient with *WNK1/HSN2* gene mutation in Japan, both of which resulted from the same homozygous mutation, c.3237_3238insT [9]. *WNK1/HSN2* with homozygous 1134–1135 ins T mutation was reported in a Japanese patient by Takagi et al. [9], and the same mutation was reported in Korea by Cho et al. [8].

Although an autonomic disorder has never been reported in HSAN type II with the WNK1/HSN2 gene mutation, our patient presented with several symptoms of autonomic disturbances. In particular, the lack of urge to defecate through decreased parasympathetic pelvic nerve activity resulted in serious disruptions in her activities of daily living. Although there have been no reports of hyperhidrosis in patients with HSAN type II, fluctuation in body temperature is one of the most common symptoms of autonomic failure. In the presence of partial hyperhidrosis, there may be peripheral autonomic dysfunction. WNK influences transient receptor potential vanilloid 4 (TRPV4) channel function, which controls osmoregulation at the cellular level and regulates water balance. Therefore, there is an association between WNK1 and severe hypertension as reported previously [17]. However, our patient did not present with hypertension. Although our examination did not reveal autonomic dysfunction, we think that the possibility of autonomic failure cannot be excluded. This is the first reported case of an autonomic disorder in a patient with the WNK/HSN2 gene mutation, and HSAN type II should be carefully considered because symptoms of autonomic dysfunction appeared in our patient.

Recurrent skin ulcers on the tips of the fingers and toes were previously reported [1, 8, 9]. Our patient had a difficult in recovering from injury and an amputated metatarsal due to osteomyelitis, but she did not develop skin ulcers. Except the autonomic disorder, her neurological examination had almost the same clinical features as those of previous patients with HSAN type II with *WNK1/HSN2* gene mutations.

NSAIDs are generally more effective than acetaminophen for arthritis with inflammation. However, in our

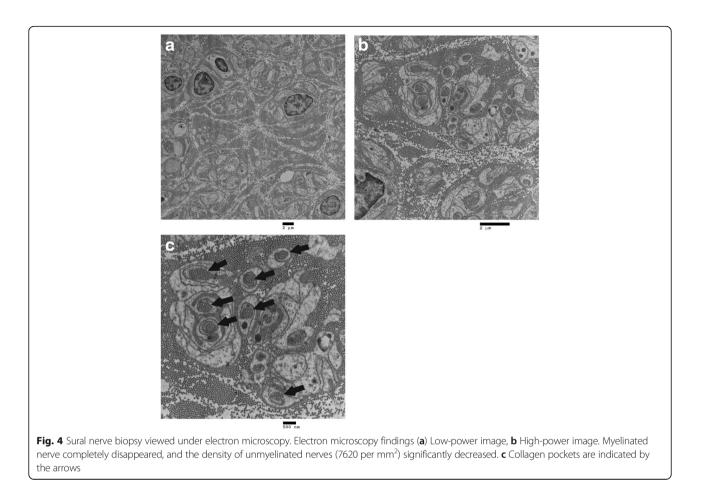

patient, acetaminophen was more effective than NSAIDs for alleviating multiple joint pain. Theoretically, her arthropathy pain was conducted by unmyelinated nerve fibers (C fibers) and was possibly modified by central pain because acetaminophen was very effective for controlling her pain, although she had a reduction in unmyelinated nerve tissue. The antinociceptive mechanism of acetaminophen is still unclear, but the theory of multiple pathways is supportive. Although acetaminophen inhibits cyclooxygenase (COX), anti-inflammatory effect of acetaminophen is weak. Acetaminophen is lipid-soluble, passes through the blood-brain barrier, and has an effect on the central nerve system [18]. Acetaminophen activates 5-hydroxytryptamine 3 receptors in the serotonergic pathways, which are part of the descending pain system, with resulting pain relief [19]. The gamma-aminobutyric acid receptor is associated with acetaminophen [20]. Cannabinoid is one of the key factors of acetaminopheninduced antinociception [21]. Moreover, TRPV1 has an important role in antinociception induced by acetaminophen in the brain [22].

The patient felt non-specific 'electric shock-like or piercing' pain suddenly, but she was innately unable to feel sharp pain because of complete demyelination. Her non-specific pain might have been phantom pain, derived from the central nervous system because it was correlated with her strong emotional episode. When she complained about non-specific pain, her father was diagnosed of cancer and reported a pins-and-needles sensation in his fingers due to peripheral nerve disorder, which was caused by anti-cancer chemotherapy. He had complained about the pins-and-needles sensation every day, and she was told that she had empathized with and imagined his pain. We suspect that her non-specific pain was central pain from this emotional episode relating to her father. A previous study reported that empathy for pain may effectively activate pain neural circuits in an individual observing another person's pain [23]. Consistent with our findings, Danzier et al. reported a 32-year-old woman with HSAN type V who experienced tension-type headaches shortly after the sudden loss of her brother, despite complete absence of physical pain [24].

Abbreviations

BPI: Brief Pain Inventory; CMAPs: Compound muscle action potentials; HADS: Hospital Anxiety and Depression scale; HSAN: Hereditary sensory and autonomic neuropathy; NRS: Numerical rating scale; NSAIDs: Non-steroidal anti-inflammatory drugs; PCS: Pain Catastrophizing Scale; TRPV4: Transient receptor potential vanilloid 4; WNK1: With-no-lysine(K)-1

Acknowledgments

The authors would like to express their appreciation to Dr. Hiroki Yamazaki, Dr. Masanori Sawamura, and Dr. Kazuhito Nishinaka for providing the patient information. The authors would like to express gratitude to Dr. Daita Kaneda for his professional comment, Dr. Nobuyuki Oka for his contribution to nerve biopsy, Dr. Tamotsu Kubori for his contribution to electromyographic evaluation, and Dr. Norio Sakai for performing the genetic diagnosis.

Funding

This report was supported in part by grants from the Research Committee for Charcot–Marie–Tooth Disease, Neuropathy and Applying Health and Technology of Ministry of Health, Welfare and Labour, Japan. This report is also supported by the Research program for conquering intractable disease from Japan Agency for Medical Research and Development, AMED.

Availability of data and materials

Not applicable.

Authors' contributions

Conception and design of the report: KY, TM, and MS. Performed the genetic diagnosis: JY and HT Contributed to the writing of the manuscript: KY, JY, TM, HT, and MS. Agreed with manuscript results and conclusions: KY, JY, TM, HT, and MS. All authors read and approved the final manuscript.

Authors' information

K.Y. is an anesthesiologist and a researcher in pain medicine and epidemiology. J.Y. is a neurologist and a researcher in neurogenetics. T.M. is a neurologist and assistant professor in the Department of Neuromodulation, Osaka University Graduate School of Medicine, Japan. H.T. is professor in the Department of Neurology and Geriatrics, Kagoshima University Graduate School of Medical and Dental Sciences, Japan, and a researcher in neurogenetics. M.S. is professor in the Department of Pain Medicine, Osaka University Graduate School of Medicine, Japan.

Competing interests

The authors declare that they have no competing interests.

Consent for publication

The patient provided consent for the publication of this report.

Ethics approval and consent to participate

The patient provided informed consent before genetic testing was performed.

All procedures followed were in accordance with the ethical standards of the responsible committee on human experimentation, the Osaka University Hospital Institutional Review Boards (No. 13484), and with the Helsinki Declaration of 1975, as revised in 2000.

Author details

¹Center for Pain Management, Osaka University Hospital, 2-15 Yamadaoka, Suita-shi, Osaka 565-0871, Japan. ²Public Health, Department of Social Medicine, Osaka University Graduate School of Medicine, 2-2 Yamadaoka, Suita-shi, Osaka 565-0871, Japan. ³Department of Neurology and Geriatrics, Kagoshima University Graduate School of Medical and Dental Sciences, 8-35-1 Sakuragaoka, Kagoshima 890-8520, Japan. ⁴Department of Neuromodulation, Osaka University Graduate School of Medicine, 2-2 Yamadaoka, Suita-shi, Osaka 565-0871, Japan. ⁵Department of Pain Medicine, Osaka University Graduate School of Medicine, 2-2 Yamadaoka, Suita-shi, Osaka 565-0871, Japan. ⁵Department of Pain Medicine, Osaka 565-0871, Japan.

Received: 13 April 2016 Accepted: 15 October 2016 Published online: 21 October 2016

References

- Rotthier A, Baets J, Timmerman V, Janssens K. Mechanisms of disease in hereditary sensory and autonomic neuropathies. Nat Rev Neurol. 2012;8:73–85.
- Lafreniere RG, MacDonald MLE, Dube MP, MacFarlane J, O'Driscoll M, Brais B, et al. Identification of a novel gene (HSN2) causing hereditary sensory and autonomic neuropathy type II through the Study of Canadian Genetic Isolates. Am J Hum Genet. 2004;74:1064–73.

- Roddier K, Thomas T, Marleau G, Gagnon AM, Dicaire MJ, St-Denis A, et al. Two mutations in the HSN2 gene explain the high prevalence of HSAN2 in French Canadians. Neurology. 2005;64:1762–7.
- Rivière JB, Verlaan DJ, Shekarabi M, Lafrenière RG, Bénard M, Der Kaloustian VM, et al. A mutation in the HSN2 gene causes sensory neuropathy type II in a Lebanese family. Ann Neurol. 2004;56:572–5.
- Davidson GL, Murphy SM, Polke JM, Laura M, Salih M, Muntoni F, et al. Frequency of mutations in the genes associated with hereditary sensory and autonomic neuropathy in a UK cohort. J Neurol. 2012;259:1673–85.
- Coen K, Pareyson D, Auer-Grumbach M, Buyse G, Goemans N, Claeys KG, et al. Novel mutations in the HSN2 gene causing hereditary sensory and autonomic neuropathy type II. Neurology. 2006;66:748–51.
- Potulska-Chromik A, Kabzińska D, Lipowska M, Kostera-Pruszczyk A, Kochański A. A novel homozygous mutation in the WNK1/HSN2 gene causing: hereditary sensory neuropathy type 2. Acta Biochim Pol. 2012;59:413–5.
- Cho HJ, Kim BJ, Suh YL, An JY, Ki CS. Novel mutation in the HSN2 gene in a Korean patient with hereditary sensory and autonomic neuropathy type 2. J Hum Genet. 2006;51:905–8.
- Takagi M, Ozawa T, Hara K, Naruse S, Ishihara T, Shimbo J, et al. New HSN2 mutation in Japanese patient with hereditary sensory and autonomic neuropathy type 2. Neurology. 2006;66:1251–2.
- 10. Wukich DK, Sung W. Charcot arthropathy of the foot and ankle: modern concepts and management review. J Diabetes Complications. 2009;23:409–26.
- Armstrong DG, Todd WF, Lavery LA, Harkless LB, Bushman TR. The natural history of acute Charcot's arthropathy in a diabetic foot specialty clinic. Diabet Med. 1997;14:357–63.
- Okuyama T, Wang XS, Akechi T, Mendoza TR, Hosaka T, Cleeland CS, et al. Japanese version of the M.D. Anderson symptom inventory: a validation study. J Pain Symptom Manage. 2003;26:1093–104.
- Uki J, Mendoza T, Cleeland CS, Nakamura Y, Takeda F. A brief cancer pain assessment tool in Japanese. J Pain Symptom Manage. 1998;16:364–73.
- 14. Zigmond AS, Snaith RP. The hospital anxiety and depression scale. Acta Psychiatr Scand. 1983;67:361–70.
- 15. Sullivan MJL, Bishiop SR, Pivik J. The pain catastrophizing scale: development and validation. Psychol Assess. 1995;7:524–32.
- Yuan J, Matsuura E, Higuchi Y, Hashiguchi A, Nakamura T, Nozuma S, et al. Hereditary sensory and autonomic neuropathy type IID caused by an SCN9A mutation. Neurology. 2013;80:1641–9.
- Fu Y, Subramanya A, Rozansky D, Cohen DM. WNK kinases influence TRPV4 channel function and localization. Am J Physiol Ren Physiol. 2006;290:F1305–14.
- Courade JP, Besse D, Delchambre C, Hanoun N, Hamon M, Eschalier A, et al. Acetaminophen distribution in the rat central nervous system. Life Sci. 2001;69:1455–64.
- Pickering G, Estève V, Loriot M-A, Eschalier A, Dubray C. Acetaminophen reinforces descending inhibitory pain pathways. Clin Pharmacol Ther. 2008;84:47–51.
- Högestätt ED, Jönsson BAG, Ermund A, Andersson DA, Björk H, Alexander JP, et al. Conversion of acetaminophen to the bioactive N-acylphenolamine AM404 via fatty acid amide hydrolase-dependent arachidonic acid conjugation in the nervous system. J Biol Chem. 2005;280:31405–12.
- Madenoğlu H, Kaçmaz M, Aksu R, Bicer C, Yaba G, Yildiz K, et al. Effects of naloxone and flumazenil on antinociceptive action of acetaminophen in rats. Curr Ther Res Clin Exp. 2010;71:111–7.
- Mallet C, Barrière DA, Ermund A, Jönsson BAG, Eschalier A, Zygmunt PM, et al. TRPV1 in brain is involved in acetaminophen-induced antinociception. PLoS One. 2010;5(9):e12748.
- Singer T, Seymour B, O'Doherty J, Kaube H, Dolan RJ, Frith CD. Empathy for pain involves the affective but not sensory components of pain. Science. 2004;303:1157–62.
- 24. Danziger N, Willer J-C. Tension-type headache as the unique pain experience of a patient with congenital insensitivity to pain. Pain. 2005;117:478–83.