

CASE REPORT Open Access

Tick-borne lymphadenopathy (TIBOLA) acquired in Southwestern Germany

Siegbert Rieg^{1*}, Sabine Schmoldt², Christian Theilacker¹, Katja de With¹, Silke Wölfel², Winfried V Kern¹ and Gerhard Dobler²

Abstract

Background: Tick-borne lymphadenopathy (TIBOLA) was first described in 1997 in a patient in France. The causative agent, *Rickettsia slovaca*, is transmitted by *Dermacentor* ticks.

Case presentation: In southwestern Germany we encountered a patient with a tick bite at the dorsal scalp that resulted in an eschar and nuchal lymphadenopathy. Additionally, fever, malaise as well as elevated inflammatory markers and transaminases occurred. The characteristic clinical picture along with positive antibody testing for rickettsiae of the tick-borne spotted fever group strongly suggest the diagnosis TIBOLA.

Conclusion: Human rickettsioses are emerging infections. Clinicians should be aware of TIBOLA as a newly described rickettsial disease. As in our case, TIBOLA may be encountered in regions/countries where *R. slovaca* and *Dermacentor* ticks are prevalent but autochthonous acquisition was not described before.

Background

Rickettsiae are obligate intracellular gram negative bacteria transmitted in the natural environment by vectors such as ticks, fleas, lice, and mites. Of medical importance are Rickettsiae of the typhus group (*R. prowazekii, R. typhi*) and Rickettsiae of the tick-borne spotted fever group (e.g. *R. rickettsii, R. conorii, R. africae*), which now compromises more than 20 different species as several new species have been identified in recent years [1].

Tick-borne lymphadenopathy (TIBOLA) was first described in 1997 in a female patient in France and is defined as the association of a tick bite resulting in an inoculation eschar on the scalp and enlargened cervical lymphnodes in the absence of a rash [2]. Although the causative agent of TIBOLA, *Rickettsia slovaca*, is prevalent in *Dermacentor* ticks in Germany, until 2009 no case of TIBOLA has been described. Here we report the first case of TIBOLA acquired in Germany.

Case presentation

In February 2009, a 67-year-old female patient sought medical advice one week after suffering from a tick

^{*} Correspondence: siegbert.rieg@uniklinik-freiburg.de

¹Center for Infectious Diseases and Travel Medicine, University Hospital
Freiburg, Hugstetter Strasse 55, 79106 Freiburg, Germany
Full list of author information is available at the end of the article



bite at the dorsal scalp. She had acquired the tick in



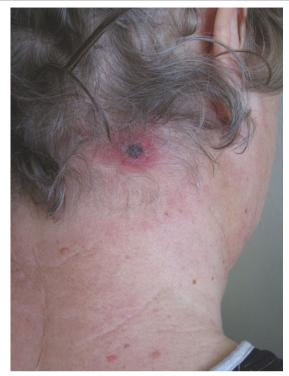

Figure 1 Inoculation eschar. A 67-year old woman with an inoculation eschar with central necrosis, edematous margins and erythematous halo at the former site of the tick bite.

empirically treated with ampicillin/sulbactam and ciprofloxacin, three days after initiation of antibiotic treatment defervescence and clinical improvement could be noticed.

In serial serum samples (day 7, 17 and 24) specific antibody testing for rickettsiae of the tick-borne spotted fever group revealed a seroconversion (indirect

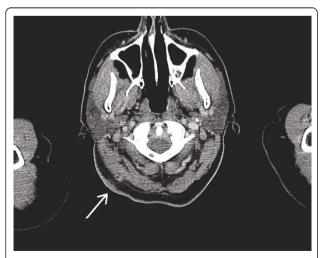

Figure 2 Head computed tomography scan. Imbibition of subcutaneous tissue underneath the eschar (arrow).

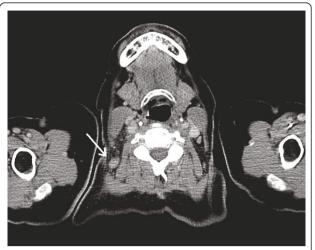

Figure 3 Neck computed tomography scan. Non-necrotizing lymphadenitis (arrow) along the draining lymph nodes without evidence of cervical or mediastinal abscess formation (courtesy of Mathias Langer, University Hospital Freiburg, Germany).

immunofluorescence assay (Figure 4): *R. conorii* IgG [Fuller Laboratories], <1:32, 1:512, 1:1024, respectively; *R. helvetica* IgG [in house], <1:32, 1:32, 1:128, respectively). Skin-biopsy of the eschar was not performed. The patient recovered without further complications, a change to specific anti-rickettsial antibiotic therapy, i.e. doxycylin was not necessary.

Human rickettsioses occur worldwide and are considered to be emerging infections [3]. One of the newly discovered rickettsial diseases is tick-borne lymphadenopathy (TIBOLA). The causative agent, *Rickettsia slovaca*, was

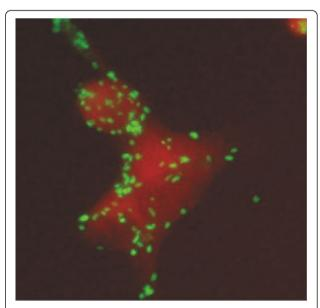

Figure 4 Indirect immunofluorescence assay using *R. conorii* (dilution 1:256).

discovered in 1968 in Slovakia, but was being considered as non-pathogenic until 1997 [2,4]. *R. slovaca* is transmitted almost exclusively by *Dermacentor marginatus* and rarely by *Dermacentor reticulatus* ticks (Figure 5).

Here we report the case of a female Caucasian patient presenting with the characteristic clinical features of TIBOLA. In our patient the tick was not available for genus and species identification, however, the season late winter/early spring and the localisation of the tick bite on the scalp strongly suggest a bite due to D. marginatus which is prevalent in the vicinity of Freiburg. Noteworthy, TIBOLA is one of the rare tick-borne diseases that is more common in the cold season. As reported in several case series, females are at higher risk of TIBOLA, the mean age is 30-35 years with a substantial proportion of cases occurring in children. Apart from TIBOLA, two other acronyms were proposed for this clinical entity: Dermacentor-borne necrosis erythema and lymphadenopathy (DEBONEL) or scalp eschar and neck lymphadenopathy after tick bite (SEN-LAT) [5].

R. slovaca has been described in Dermacentor ticks in many European countries including France, Greece, Hungary, Spain, Italy, Switzerland, Austria, Russia, Ukraine, Armenia, and others. In Germany, *R. slovaca* has been found in *D. marginatus* ticks in Baden-Wuerttemberg in the area of the Rhine valley [6] and recently in the Main valley in the vicinity of Aschaffenburg, Bayaria [7].

Within the last years, detection of *R. slovaca* from human cases has been increasingly reported from France, Hungary, Spain and Italy [4,8-10]. It is remarkable that



Figure 5 Adult *Dermacentor* **spp**. ticks are vectors of *R. slovaca* and *R. raoultii*. *D. marginatus* and *D. reticulatus* tick bites are preferentially located in the scalp region, the majority of tick bites occur during the colder months. *R. slovaca* and *R. raoultii* are maintained within *Dermacentor* spp. by transovarial and transstadial transmission (courtesy of Heinz Mehlhorn, Duesseldorf University, Germany).

although *R. slovaca* was isolated in ticks in Germany already 30 years ago, no human case of TIBOLA in Germany has been described until recently. As a consequence of the case presented here and another case of 2009 from southern Rhineland-Palatinate [7], Germany must be added to the list of countries where autochthonous acquisition of TIBOLA has occurred. *R. slovaca* infections seem to be more widespread over Germany as has been found so far since our case was several hundred kilometers south of the case described in Rhineland-Palatinate. Including the recently described detection of *Rickettsia aeschlimannii*, up to now seven rickettsial species have been reported in Germany [11].

Apart from R. slovaca, the rickettsial genotypes RpA4, DnS14 and DnS28 belonging to a new spotted fever group species recently named R. raoultii have been implicated in the etiology of TIBOLA [12]. Due to only minor antigenetic differences among all spotted fever group rickettsiae, serology is not able to discriminate within members of this group and unambiguous (sub) species-specific diagnosis can only be made by PCR from skin biopsies or swab specimen of the eschar [13]. As R. raoultii is prevalent in D. reticulatis ticks in southern Germany and skin biopsy/PCR was not performed, we cannot rule out TIBOLA due to R. raoultii. However, our patient suffered from high fever and pronounced malaise. This strongly favours an infection due to R. slovaca since R. raoultii is considered to be less pathogenic and to cause a milder form of TIBOLA [12,14].

Noteworthy, apart from fever and malaise our patient presented with moderately elevated transaminases indicating hepatic involvement in the course of infection. Further evaluation included abdominal/hepatic ultrasonography which was unremarkable. Antibody testing for *Coxiella burnetii* was negative. Improvement of ALT/AST during antibiotic treatment argues against drug induced hepatitis due to ampicillin/sulbactam or ciprofloxacin.

The differential diagnosis in patients with an eschar includes rickettsial infections, cutaneous anthrax, tularaemia, necrotic arachnidism (brown recluse spider bite), scrub typhus (*Orientia tsutsugamushi*), rat bite fever (*Spirillum minus*), staphylococcal or streptococcal ecthyma, and, as discussed recently, infection due to *Bartonella henselae* [5]. However, in the context of a previous tick bite, infection due to *Francisella tularensis*, or possibly *B. henselae*, as well as staphylococcal or streptococcal superinfection occur as most likely diagnoses.

As for other rickettsioses the treatment of choice is considered to be a 7 to 10 day course of doxycycline (100 mg twice daily for adults), with ciprofloxacin or azithromycin/clarithromycin as possible alternative

agents. Severe complications as seen in other rickettsiosis (e.g. epidemic typhus, Rocky Mountain Spotted Fever, Mediterranean Spotted Fever) have not been described in TIBOLA so far.

Conclusions

Our knowledge on geographic distribution, epidemiology and ecology of rickettsiae is currently evolving. The prevalence of rickettsial diseases in Germany and elsewhere is probably underestimated. TIBOLA should be noticed as an emerging infection, partly due to an increasing spread of *Dermacentor marginatus* ticks. Clinicians should be aware of TIBOLA as a tick-borne disease as well as of the local prevalence of rickettsial species and their potential vectors. In typical cases (as in the patient reported here) awareness of TIBOLA enables a rather reliable clinical diagnosis that typically results in incisive diagnostic approaches and simple, unexpensive treatment.

Consent

Written informed consent was obtained from the patient for publication of this case report.

Acknowledgements and Funding

We thank Prof. Heinz Mehlhorn, Duesseldorf University, for providing the photograph of *Dermacentor* spp. and Prof. Mathias Langer, Radiology Department, University Hospital Freiburg, for providing the computed tomography scans.

Author details

¹Center for Infectious Diseases and Travel Medicine, University Hospital Freiburg, Hugstetter Strasse 55, 79106 Freiburg, Germany. ²Bundeswehr Institute of Microbiology, Neuherbergstrasse 11, 80937 Munich, Germany.

Authors' contributions

SR took care of the patient and drafted and wrote the manuscript. SSch confirmed immunofluorescence assays and contributed to draft the manuscript. CT took care of the patient and revised the manuscript. KdW took care of the patient and revised the manuscript. SW performed and interpreted immunofluorescence assays and contributed to draft the manuscript. WWK coordinated and edited the manuscript. GD confirmed immunofluorescence assay results and contributed in coordination and editing of the manuscript. All authors have read the manuscript and approved its final version.

Competing interests

The authors declare that they have no competing interests.

Received: 1 February 2011 Accepted: 10 June 2011 Published: 10 June 2011

References

- Dobler G, Wolfel R: Typhus and other rickettsioses: emerging infections in Germany. Dtsch Arztebl Int 2009, 106:348-354.
- Raoult D, Berbis P, Roux V, Xu W, Maurin M: A new tick-transmitted disease due to Rickettsia slovaca. Lancet 1997, 350:112-113.
- Walker DH, Paddock CD, Dumler JS: Emerging and re-emerging ticktransmitted rickettsial and ehrlichial infections. Med Clin North Am 2008, 92:1345-61.
- Lakos A: Tick-borne lymphadenopathy–a new rickettsial disease? Lancet 1997, 350:1006.

- Angelakis E, Pulcini C, Waton J, Imbert P, Socolovschi C, Edouard S, et al: Scalp eschar and neck lymphadenopathy caused by Bartonella henselae after Tick Bite. Clin Infect Dis 2010, 50:549-551.
- Rehacek J, Liebisch A, Urvolgyi J, Kovacova E: Rickettsiae of the spotted fever isolated from Dermacentor marginatus ticks in South Germany. Zentralbl Bakteriol Oria A 1977, 239:275-281.
- Pluta S, Tewald F, Hartelt K, Oehme R, Kimmig P, Mackenstedt U: Rickettsia slovaca in Dermacentor marginatus ticks, Germany. Emerg Infect Dis 2009, 15:2077-2078
- Oteo JA, Ibarra V, Blanco JR, Martinez dAV, Marquez FJ, Portillo A, et al: Dermacentor-borne necrosis erythema and lymphadenopathy: clinical and epidemiological features of a new tick-borne disease. Clin Microbiol Infect 2004. 10:377-331.
- Raoult D, Lakos A, Fenollar F, Beytout J, Brouqui P, Fournier PE: Spotless rickettsiosis caused by Rickettsia slovaca and associated with Dermacentor ticks. Clin Infect Dis 2002, 34:1331-1336.
- Selmi M, Bertolotti L, Tomassone L, Mannelli A: Rickettsia slovaca in Dermacentor marginatus and tick-borne lymphadenopathy, Tuscany, Italy. Emerg Infect Dis 2008, 14:817-820.
- Rumer L, Graser E, Hillebrand T, Talaska T, Dautel H, Mediannikov O, et al: Rickettsia aeschlimannii in Hyalomma marginatum ticks, Germany. Emerg Infect Dis 2011, 17:325-326.
- Parola P, Rovery C, Rolain JM, Brouqui P, Davoust B, Raoult D: Rickettsia slovaca and R. raoultii in tick-borne Rickettsioses. Emerg Infect Dis 2009, 15:1105-1108
- Bechah Y, Socolovschi C, Raoult D: Identification of rickettsial infections by using cutaneous swab specimens and PCR. Emerg Infect Dis 2011, 17:83-86.
- Ibarra V, Oteo JA, Portillo A, Santibanez S, Blanco JR, Metola L, et al: Rickettsia slovaca infection: DEBONEL/TIBOLA. Ann N Y Acad Sci 2006, 1078:206-214.

Pre-publication history

The pre-publication history for this paper can be accessed here: http://www.biomedcentral.com/1471-2334/11/167/prepub

doi:10.1186/1471-2334-11-167

Cite this article as: Rieg *et al.*: Tick-borne lymphadenopathy (TIBOLA) acquired in Southwestern Germany. *BMC Infectious Diseases* 2011 11:167.

Submit your next manuscript to BioMed Central and take full advantage of:

- Convenient online submission
- Thorough peer review
- No space constraints or color figure charges
- Immediate publication on acceptance
- Inclusion in PubMed, CAS, Scopus and Google Scholar
- Research which is freely available for redistribution

Submit your manuscript at www.biomedcentral.com/submit

